# A Study on the Morphology of the Suprascapular Notch and Its Distance from the Glenoid Cavity

MURALIDHAR REDDY SANGAM, SATTIRAJU SRI SARADA DEVI, KARUMANCHI KRUPADANAM, KOLLA ANASUYA

### ABSTRACT

Anatomy Section

**Introduction:** A suprascapular nerve entrapment can occur at the suprascapular notch or at the spinoglenoid notch. So, the size and shape of the suprascapular notch are associated with suprascapular entrapment neuropathy as well as with an injury to the suprascapular nerve in arthroscopic procedures. The knowledge on the variations along the course of the nerve is important in understanding the source of the entrapment syndrome.

**Material and Methods:** The present study was carried out on 104 scapulae which were obtained from the Department of Anatomy, NRI Medical College and from other nearby medical colleges. The suprascapular notches in the scapulae were classified, based on the descriptions of Rengachary et al and Ticker et al. The distance between the suprascapular notch

and the supraglenoid tubercle, and the distance between the posterior rim of the glenoid cavity and the medial wall of the spinoglenoid notch at the base of the scapular spine, were determined. The data were analyzed statistically.

**Results:** Based on the Rengachary classification, the type III notch was more common. The suprascapular foramen was observed in 2 scapulae. In 56.73% scapulae, the superior transverse diameter was greater than the maximum depth. The U shaped notch (69.23%) was more common. 2.88% and 8.65% scapulae fell short of the mentioned respective safe zone distances from the margin of the glenoid cavity.

**Conclusion:** Such studies may be useful in understanding the role of the notch in causing nerve entrapment and to prevent iatrogenic nerve injuries while posterior approaches are made to the shoulder joint.

Key Words: Suprascapular notch, Entrapment, Glenoid cavity, Spinoglenoid notch

### **INTRODUCTION**

The supra scapular notch is situated in the lateral part of the superior border of the scapula, adjacent to the base of the coracoid process. The notch is converted into a foramen by the transverse scapular ligament and it serves as a passage for the suprascapular nerve. Suprascapular nerve entrapment is an acquired neuropathy which is secondary to the compression of the nerve, in the bony suprascapular notch [1, 2]. The suprascapular notch is an important landmark of the suprascapular nerve during arthroscopic shoulder operations [3, 4]. The distance between the suprascapular notch and the margin of the glenoid cavity is critical during open surgical procedures which require dissection of the posterior aspect of the shoulder joint [5, 6]. Knowing the anatomical variations in detail, along the course of the suprascapular nerve, is important for a better understanding of the location and the source of the entrapment syndrome.

The present study was taken up as the literature revealed that only very little data was available on the morphology of the suprascapular notch, particularly in the south Indian population. This study also provided data on the association of the safe zone distance of the suprascapular notch from the margin of the glenoid cavity.

#### MATERIAL AND METHODS

The present study was carried out on 104 dried scapulae of unknown sex, which were obtained from the Department of Anatomy, NRI Medical College, AP, India and from other nearby medical colleges. The broken scapulae were excluded from the study. The suprascapular notches in the scapulae were classified, based on

Journal of Clinical and Diagnostic Research. 2013 February, Vol-7(2): 189-192

the descriptions of Rengachary et al., [1] Natsis et al., [7] and Ticker et al. [8] The suprascapular notch of each scapula was measured to check for the following details [Table/Fig-1].

The Superior Transverse Diameter (STD): The maximum horizontal distance between the superior corners of the notch.

The Middle Transverse Diameter (MTD): The maximum horizontal distance between the margins of the notch.

**Maximum Depth (MD):** The maximum vertical distance between the deepest point of the notch to the imaginary plane between the superior corners of the notch.

In the scapulae where the notch was absent and in those with a suprascapular foramen, these measurements were not recorded.

The distance between the deepest point of the suprascapular notch and the supra glenoid tubercle [Table/Fig-2], and the distance

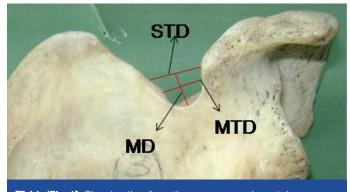

[Table/Fig-1]: Showing the dimentions suprascapular notch

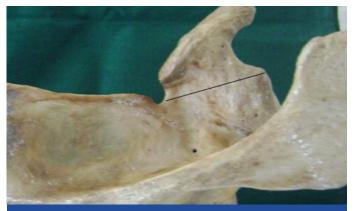

[Table/Fig-2]: Showing the distance between suprascapular notch and margin of glenoid cavity

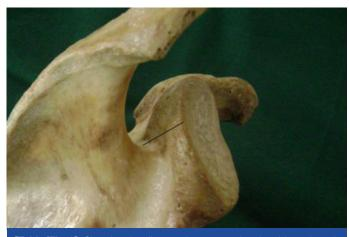

[Table/Fig-3]: Showing the distance between spinoglenoid notch and the margin of glenoid cavity

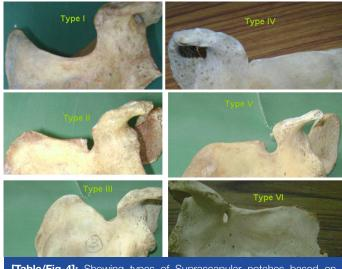

[Table/Fig-4]: Showing types of Suprascapular notches based on Rengachary classification

between the medial wall of the spinoglenoid notch at the base of scapular spine and the posterior rim of the glenoid cavity [Table/ Fig-3] were measured.

The measurements were taken by using slide vernier calipers and they were recorded in millimetres. The data was analyzed statistically.

#### RESULTS

Based on the Rengachary classification, the frequencies of the various types of suprascapular notches which were observed in the present study were as follows: type I – 22/104 (21.15%), type

II – 9/104 (8.65%), type III – 62/104 (59.61%), type IV – 3/104 (2.88%), type V – 6/104 (5.76%) and type VI – 2/104 (1.92%). U - type notches were observed in 76 (73.07%) scapulae and V – type notches were observed in 28 (26.92%) scapulae [Table/ Fig-4]. A partial ossification of the ligament was observed in 6 (5.76%) scapulae and a complete ossification of the ligament ie. a suprascapular foramen was observed in 2 (1.93%) scapulae.

[Table/Fig-5] shows the dimensions of various types of suprascapular notches. In 59 (56.73%) scapulae, the STD was more than the MD, in 15 (14.42%), the STD was less than the MD and in 6 (5.76%) scapulae, the STD was equal to the MD.

The distance between the suprascapular notch and the supraglenoid tubercle varied with the type of notch, but the difference was not statistically significant. The mean distance was  $29.06 \pm 2.9$  mm. Minimum distances were observed in the scapulae with the types III and II notches. The least mean distances were observed in the types II and IV scapulae. [Table/Fig-6] shows the details of the distance between the suprascapular notch and the supraglenoid tubercle in various types of notches.

The mean distance between the posterior rim of the glenoid cavity and the medial wall of the spinoglenoid notch was  $16.31 \pm 1.84$ mm. Minimum distances were observed in the scapulae with the types I, III and V notches. The least mean distance was observed in the type IV scapulae. [Table/Fig-7] shows the details of the distance between the posterior rim of the glenoid cavity and the medial wall of the spinoglenoid notch in various types of notches.

#### DISCUSSION

Several descriptions of the suprascapular notch variations have been studied in different populations - Hrdicka [9], Olivier [10], Rengachary et al., [1, 2] Ticker et al., [8] Bayramoglu et al., [11] Natsis et al., [7] Sinkeet [12], Wang [13] and Polgui [14]. A difference in the classification of the notches had been mentioned by earlier authors. Rengachary et al., [1, 2] classified the suprascapular notch into six types, based on its shape. Type I - the entire superior border of the scapula shows a wide depression from the medial superior angle to the base of the coracoid process, type II - a wide, blunt, v-shaped notch, type III - a symmetrical, u-shaped notch with parallel margins, type IV – a small, v-shaped notch, type V – similar to type III with the medial part of the ligament ossified and type VI - with the ligament completely ossified and forming a foramen [Table/Fig-4]. In the present study, the type III notch was more common and this observation was similar to that of other studies. The second common type was type I, which was similar to the observation of Sinkeet et al., [12] but it differed from the findings of Rengachary et al., [1, 2] and Natsis et al., [7] who described type II as the second common type of notch. Type VI is the least common type and this finding was similar to that of Rengachary et al., [1, 2] and Sinkeet et al., [12]. [Table/Fig-8] shows the comparison of the frequencies of various types of suprascapular notches in different populations, based on the Rengachary classification.

Natsis et al., [7] proposed a classification which was based on a study which was done on 423 scapulae. Type I – without a discrete notch, type II – a notch with the longest transverse diameter, type III – a notch with the longest vertical diameter, type IV – a bony foramen and type V – a notch and a foramen. In the present study, the presence of both the notch and the foramen was not observed. [Table/Fig-9] shows the comparison of the frequencies of various types of suprascapular notches in different populations, based on Natsis et al's classification.

Muralidhar Reddy Sangam et al., A Study on the Morphology of the Suprascapular Notch and Its Distance from the Glenoid Cavity

Type of notch (Rengachary Classification)	Superior transverse diameter (STD) Mean ± SD	Middle transverse diameter (MTD) Mean ± SD	Maximum depth (MD) Mean ± SD
1	-	-	-
П	8.58 ±1.82	4.73 ± 1.45	6.5 ± 1.57
Ш	10.63 ± 3.06	8.65 ± 2.57	7.11 ± 2.41
IV	2.64 ± 0.68	1.75 ± 0.63	2.06 ± 0.33
V	5.65 ± 0.9	7.6 ± 1.92	9.09 ± 2.69
VI	-	-	-
[Table/Fig-5]: Dimensions of various types suprascapular notches			

[Iable/Fig-5]: Dimensions of various types suprascapular notches

Type of notch (Rengachary Classification)	Mean ± SD	Range
1	28.9±2.37	24.62 - 32.34
П	27.12±4.2	20.16 - 33.3
Ш	29.53±2.4	19.86 – 36.4
IV	27.77±3.7	23.57 – 32.64
V	28.57±2.5	25.1 – 32.11
VI	28.17 ±0.57	27.6 – 28.74

[Table/Fig-6]: Distance between suprascapular notch and supraglenoid tubercle in various types of notches.

Type of notch (Rengachary Classification)	Mean ± SD	Range
1	16.4 ±2.08	12.59 – 21.19
П	17.66 ±1.6	14.86 – 19.64
Ш	16.03 ± 1.55	12.42 - 21.09
IV	14.81 ± 0.42	14.21 – 15.12
V	16.44 ± 1.89	13.92 – 19.05
VI	20.2 ± 0.7	19.5 – 20.91
[Table/Fig-7]: Distance between posterior rim of glenoid cavity and		

medial wall of spinoglenoid notch in various types of notches.

Type of notch	Rengachary et al (America) [1, 2]	Natsis et al (Greek) [7]	Sinkeet et al (Kenya) [12]	Present study (India)
I	6%	8%	22%	21.15%
П	24%	31%	21%	8.65%
Ш	40%	48%	29%	59.61%
IV	13%	3%	5%	2.88%
V	11%	6%	18%	5.76%
VI	6%	4%	4%	1.93%
[Table/F	[Table/Fig-8]: Comparison of frequency of various types of suprascapular			

notches in different populations based on Rengachary classification.

Type of notch	Natsis et al (Greek) [7]	Wang (Chinese) [13]	Present study (India)
I	8.3%	28%	21.25%
11	41.85%	58.16%	56.73%
Ш	41.85%	28.23%	14.42%
IV	7.3%	3%	1.92%
V	0.7%	-	-
[Table/Fig-9]: Comparison of frequency of various types of suprascapu-			

[Table/Fig-9]: Comparison of frequency of various types of suprascapular notches in different populations based on Natsis et al classification.

Study	STD>MD	STD <md< th=""><th>STD=MD</th></md<>	STD=MD
Rengachary (America) [1,2]	31%	48%	-
Natsis (Greek) [7]	41.85%	41.85%	-
Ticker (America) [8]	33%	31%	-
Urguden (Turkish) [16]	24%	40%	-
Polguj (Poland) [14]	57.7%	24.4%	2.3%
Present study (India)	56.73%	14.42%	5.76%
Table/Fig-101. Comparison of dimensions of suprescenular notch in			

[Table/Fig-10]: Comparison of dimensions of suprascapular notch in different populations.

Study	U-type	V-type
Ticker et al [8]	77%	23%
Bayramoglu [11]	62.5%	25%
Duparc [17]	63.3%	36.7%
Present study	69.23%	26.92%
[Table/Fig-11]: Comparitive distribution U and V type of notches in different studies		

Population	Author	Presence of notch
French	Olivier [10]	5 - 6.5%
Italian	Vallois [18]	6.1%
Greek	Natsis [7]	7.3%
Turkish	Urguden [16] Bayramoglu [11]	6 – 12.5%
America	Edelson [19] Tubbs [20] Rengachary [1, 2]	3.7% 3.7% 4%
Alaskan Eskimos	Hrdicka [9]	0.3%
Native America	Hrdicka [9]	2.1 – 2.9%
India	Present study	1.93%
[Table/Fig-12]: Comparative distribution of suprascapular foramen in different populations.		

In the present study, the STD of the notch was more than the MD in 56.73% scapulae, the STD was less than the MD in 14.42% and the STD was equal to the MD in 5.76% scapulae. In 23.06% scapulae, the dimensions could not be determined. [Table/Fig-10] shows the comparison of the dimensions of the suprascapular notch in different populations.

Dunkelgrun et al., [15] stated that the U-shaped notch had a large area than the V-shaped notch, leading to an assumption that the V-shaped notch was more likely to be connected with the nerve entrapment. In the present study, the U-shaped notch was more common (69.23%) than the V-shaped notch (26.92%). This finding was similar to those of various other studies, as has been shown in [Table/Fig-11].

A complete ossification of the superior transverse scapular ligament, which converted the notch into a foramen, was observed in 2/104 (1.93%) scapulae in the present study. The literature revealed that the incidence of the suprascapular foramen was different in different populations. [Table/Fig-12] shows the comparative distribution of the suprascapular foramen in different populations.

The distance between the suprascapular notch and the margin of the glenoid cavity is critical during open surgical procedures which require dissection of the posterior shoulder joint, as has been described by De Mulder et al., [5] and Warner et al. [6] In order to avoid injuries to the suprascapular nerve during these procedures, a safe zone has been described, based on the critical distance within which they can be done safely [3]. It has been reported that 2.3 cm. from the glenoid rim, at the level of the superior rim of the glenoid and 1.4 cm. from the posterior rim of the glenoid, at the level of the base of the scapular spine are safe. In the present study, the mean distances were 2.9 cm. and 1.6 cm. respectively. But 3/104 (2.88%) and 9/104 (8.65%) scapulae fell short of the respective critical distances which have been mentioned for the safe zones. A similar study was carried out by Sinkeet et al., [12] in the Kenyan population, which described that 5.9% and 12% scapulae fell short of the critical distances respectively. Urguden et al., [16] described that the type IV scapular notches had the lowest distance between the notch and supraglenoid tubercle. This implies that the defined safe zone may be inadequate for avoiding suprascapular nerve injuries during shoulder procedures. Hence, there is a need to take extra care during shoulder procedures, to avoid nerve injuries.

#### CONCLUSION

A study on the morphology of the suprascapular notch is useful, as the notch is the common site of nerve compression. The type of notch may be the cause of a nerve entrapment. The determination of the notch type, particularly in rotator cuff tears, is helpful in avoiding iatrogenic nerve lesions. A study on the safe zone distances is of surgical importance in avoiding injuries to the suprascapular nerve during shoulder procedures.

#### ACKNOWLEDGEMENTS

We sincerely thank the Department of Anatomy, Siddhartha Medical College, Vijayawada and the Department of Anatomy, Pinnamaneni Siddhartha Institute of Medical Sciences, Gannavaram, for granting the permission to carry out the study in their colleges.

#### REFERENCES

- Rengachary SS, Burr D, Lucas S, Hassanein KM, Mohn MP, Matzke H. Suprascapular entrapment neuropathy: a clinical, anatomical and comparative study. Part 1. *Neurosurgery*. 1979; 5: 441-46.
- [2] Rengachary SS, Burr D, Lucas S, Hassanein KM, Mohn MP, Matzke H. Suprascapular entrapment neuropathy: a clinical, anatomical and comparative study. Part 2. *Neurosurgery*. 1979; 5: 447-51.
- [3] Bigliani LU, Dalsey RM, Mc Cann PD, April EW. An anatomical study of suprascapular nerve. Arthroscopy. 1990; 6: 301-05.
- [4] Shishido H, Kikuchi S. Injury to the suprascapular nerve during shoulder joint surgery: an anatomical study. J Shoulder Elbow Surg. 2001; 10: 372-76.

#### AUTHOR(S):

- 1. Muralidhar Reddy Sangam
- 2. Sattiraju Sri Sarada Devi
- 3. Karumanchi Krupadanam
- 4. Kolla Anasuya

#### PARTICULARS OF CONTRIBUTORS:

- Associate Professor, Department of Anatomy, NRI Medical College, Chinakakani, Guntur, AP, India.
- 2. Professor and HOD, Department of Anatomy, NRI Medical College, Chinakakani, Guntur, AP, India.
- Professor, Department of Anatomy, NRI Medical College, Chinakakani, Guntur, AP, India.
- 4. Professor, Department of Anatomy, NRI Medical College, Chinakakani, Guntur, AP, India.

- [5] De Mulder K, Marynissen H, Van Laere C. Arthroscopic transglenoid suture of Bankart lesions. Acta Orthop Belg. 1998; 64 160-66.
- [6] Warner JJP, Krushell RJ, Masquelet A, Gerber C. Anatomy and relationships of suprascapular nerve: anatomical constraints to mobilization of the supraspinatus and infraspinatus muscles in management of massive rotator-cuff tears. *J Bone Joint Surg Am.* 1992; 74: 36-45.
- [7] Natsis K, Totlis T, Tsikaras P, Appell HJ, Skandalakis K. Proposal for classification of the suprascapular notch: a study on 423 dried scapulas. *Clin Anat.* 2007; 20: 135-39.
- [8] Ticker JB, Djurasovic M, Strauch RJ, April EW, Pollock RG, Flatow EL, Bigliani LU. The incidence of ganglion cysts and other variations in anatomy along the course of suprascapular nerve. *J Shoulder Elbow Surg.* 1998; 7: 472-78.
- [9] Hrdicka A. The adult scapula: additional observations and measurements. Am J Phys Antropol. 1942; 29: 363-415.
- [10] Olivier G. Pratique antropologique. Le Scapulum. Vigot Freres. 1960; Paris.
- [11] Bayramoglu A, Demiryurek D, Tuccar E, Erbil M, Aldur MM, Tetik O, Doral MN. Variations in anatomy at the suprascapular notch possibly causing suprascapular nerve entrapment: an anatomical study. *Knee Surg Sport Trum Arthros.* 2003; 11: 393-98.
- [12] Sinkeet SR, Awori KO, Odula PO, Ogeng JA, Mwachaka PM. The suprascapular notch: its morphology and distance from the glenoid cavity in a Kenyan population. *Folia Morphol.* 2010; 69 (4): 241-45.
- [13] Wang HJ, Chen C, Wu LP, Pan CQ, Zhang WJ, Li YK. Variable morphology of suprascapular notch: an investigation and quantitative measurements in Chinese population. *Clin Anat.* 2011; 24: 47-55.
- [14] Polguj M, Jedrzejewski KS, Podgorski M, Topol M. Correlation between morphometry of the suprascapular notch and anthropometric measurements of the scapula. *Folia Morphol.* 2011; 70 (2): 109-15.
- [15] Dunkelgrun M, Lesaka K, Park SS, Kummer FJ, Zuckkerman JD. Interobserver reliability and intraobserver reproducibility in suprascapular notch typing. *Bull Hosp Joint Dis.* 2003; 61: 118-22.
- [16] Urguden M, Ozdemir H, Donmez B, Bilbasar H, Oguz N. Is there any effect of suprascapular notch type in iatrogenic suprascapular nerve lesions? An anatomical study. *Knee Surg Sports Traumatol Arthrosc.* 2004; 241-45.
- [17] Duparc F, Coquerel D, Ozeel J, Noyon M, Gerometta A, Michot CH. Anatomical basis of the suprascapular nerve entrapment and clinical relevance of the supraspinatus fascia. *Surg Rad Anat.* 2010; 32: 277-84.
- [18] Vallois HV. L'os acromial dans les races humaine. L'anthropologie. 1925; 35: 977-1022.
- [19] Edelson JG. Bony bridges and other variations of the suprascapular notch. J Bone Joint Surg Br. 1995; 77: 505-06.
- [20] Tubbs RS, Smyth MD, Salter G, Oakes WJ. Anomalous traversement of the suprascapular artery through the suprascapular notch: a possible mechanism for undiagnosed shoulder pain? *Med Sci Monit.* 2003; 9: 116-19.

# NAME, ADDRESS, E-MAIL ID OF THE CORRESPONDING AUTHOR:

Dr. Muralidhar Reddy Sangam, Associate Professor of Anatomy, NRI Medical College, Chinakakani, Guntur District, Andhra Pradesh -522 503, India. Phone: 08645 – 236 777; Fax: 234577, 237404. Mobile No: 9440668501 E-mail: murali\_sangam@yahoo.co.in

# FINANCIAL OR OTHER COMPETING INTERESTS: None.

Date of Submission: Jul 16, 2012 Date of Peer Review: Aug 13, 2012 Date of Acceptance: Dec 07, 2012 Date of Publishing: Feb 01, 2013